

LAB 24: DISSECTION: ORBIT AND EAR

GOALS

1. Identify the bony walls and foramina of the orbit.
2. Open the orbit via a superior approach on both sides and dissect its contents.
3. Find the lacrimal gland in the cadaver and study the lacrimal apparatus on a model.
4. Dissect the orbit from an anterior approach on both sides to study the eyelids and the structures in the floor of the orbit.
5. Examine the auricle and study the external acoustic meatus.
6. Open the roof of the tympanic cavity and examine it using a pen light and magnifying glass.
7. Trace the course of the facial nerve in the facial canal.

ORBIT

We will dissect the orbit from two approaches:

- 1 from the **superior**, by removing the **orbital plate of the frontal bone**, and
- 2 from the **anterior**, by **removing or reflecting the eyelids**.

Osteology

Bony Walls and Foramina of the Orbit

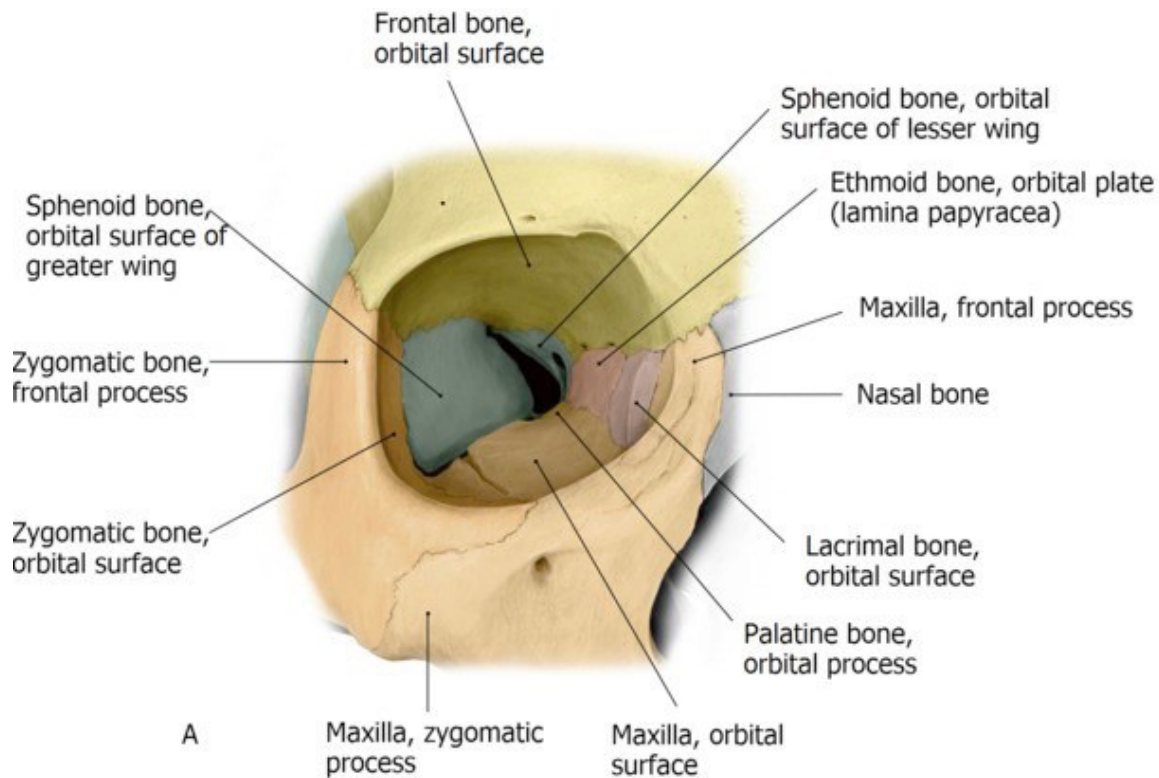

Figure 1. Bones of the orbit. Right orbit, anterior view.

SKULL TIME: Before beginning the dissection, review the bony walls of the orbit and the foramina in the orbit that transmit nerves and vessels. Visualize the orbit as a four-sided pyramid—wide anteriorly and narrow posteriorly. Seven bones contribute to the orbital walls.

- **Medial Wall**
 - **Lacrimal bone**
 - Nasolacrimal canal
 - **Orbital plate of ethmoid bone [a.k.a. lamina papyracea]**
 - Anterior and posterior ethmoidal foramina
- **Lateral Wall**
 - **Zygomatic bone**
 - **Greater wing of sphenoid bone**
- **Roof**
 - **Frontal bone (orbital plate)**
 - Supra-orbital foramen (or notch)

- **Floor**
 - **Maxilla**
 - Infraorbital fissure (on the floor of the orbit) and infraorbital foramen (on the face)
 - **Zygomatic bone**
- **Apex of Orbit**
 - **Lesser wing of sphenoid bone**
 - Superior and inferior orbital fissures
 - Optic canal
 - A small part of the apex is formed by the **palatine bone**

Important Relationships of Orbit to Other Regions of the Head

- Above the orbit is the **anterior cranial fossa**
- Below the orbits are the **maxillary air sinuses**
- Medial to the orbits are the **ethmoidal air cells**: Separated only by the “paper thin” orbital plate of the ethmoid bone (lamina papyracea)



ONE side: Open the superior aspect of the orbit on the same side that you completed the facial dissection.

Strip the dura mater from the floor of the anterior cranial fossa with forceps or a hemostat. **With a chisel and hammer lightly score (crack) the thin orbital plate of the frontal bone.** Use forceps or bone rongeurs to remove the bone fragments.

Now chip away the apex of the orbit by removing the lesser wing of the sphenoid bone. Remove the bone where the **X** is in Figure 2.

The cone-shaped orbit is now open from above, but it is likely covered by the **periorbita** (a layer of periosteum).

You should see the large flat **frontal nerve** just deep to the periorbita. Use scissors to carefully cut away the periorbita.

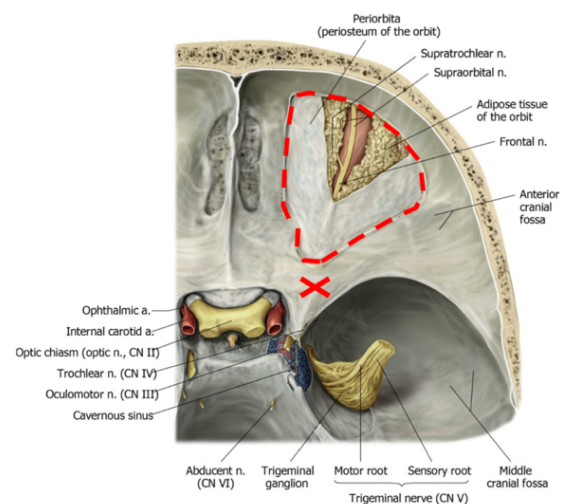

Figure 2. Superior orbit.

The orbit contains quite a bit of fatty tissue to cushion the eyeball. Use small forceps to pick away the fat.



Note

Patience is a requirement here!

Figure 3.

Superior Structures of the Orbit

Let's now consider that most structures enter the orbit posteriorly. Most of the extra-ocular muscles originate at the orbit's apex.

The **rectus muscles** originate from a structure called the **common tendinous ring** (ring of Zinn) that encircles the bony apex of the orbit.

Most structures that enter the orbit posteriorly do so through the center of the tendinous ring.

Three structures DO NOT—they enter the orbit above the tendinous ring, so these are structures that you will identify first as you dissect the orbit from a superior approach. These structures are:

- **Lacrimal nerve**
- **Frontal nerve**
- **Trochlear nerve**

MNEMONIC



Let's Frolic Tonight is a mnemonic to help you remember.

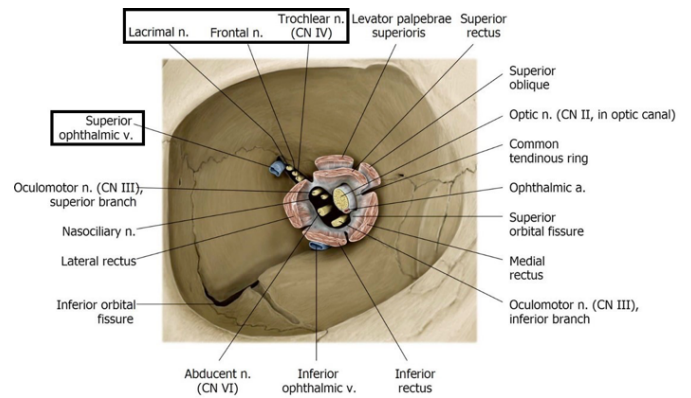

Figure 4.

Trace the **frontal nerve** forward till it branches into **supratrochlear** and **supra-orbital nerves**.

The tortuous **supra-orbital artery** accompanies the nerve of the same name.

Locate the **levator palpebrae superioris** (LPS) muscle just deep to the frontal nerve.

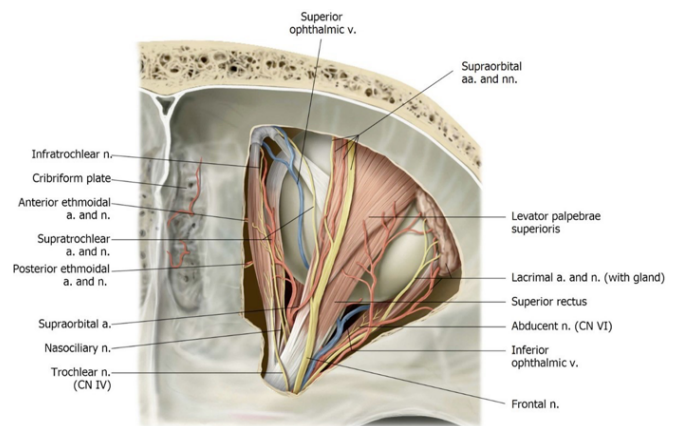

Figure 5.



QUESTION

What is the function of the LPS muscle?

Coursing along the superior margin of the lateral wall of the orbit, above the lateral rectus muscle, see if you can identify the thin, flat **lacrimal nerve** heading toward the **lacrimal gland**. See [Figure 5](#). The thin, tortuous **lacrimal artery** travels with the lacrimal nerve.



QUESTION

What are the functions of the frontal and lacrimal nerves?



QUESTION

Which division of the trigeminal nerve gives rise to the frontal and lacrimal nerves?

Extraocular Muscles

With forceps, elevate the LPS. Below and parallel to LPS, you will now see the **superior rectus muscle**.

Along the medial edge of the exposed orbit, locate the fleshy belly of the **superior oblique muscle**. At the upper medial corner of the orbit, the tendon of the superior oblique suddenly turns medially onto the superior surface of the eyeball. It does so through a pulley made of cartilage called the **trochlea** (you won't see this without chipping away bone from the upper medial corner of the orbit).

Below and parallel to the superior oblique, locate the **medial rectus muscle**. Traveling along the lateral wall of the orbit, locate the **lateral rectus muscle**.

The other two extra-ocular muscles, the **inferior rectus** and **inferior oblique**, are on the floor of the orbit and can't be seen from this view (we will look for these during our anterior approach).

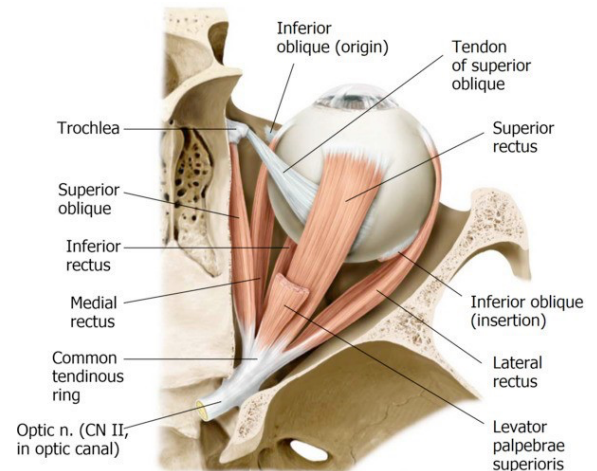

Figure 6. Extraocular muscles.

The **trochlear nerve** is very thin and hard to identify in the cranial cavity. In the orbit, it can be identified best as it enters the superior surface of the superior oblique muscle. Probe along the superior border of the muscle and see if you can find the flat, white trochlear nerve penetrating the muscle.



Cut and reflect the following muscles and nerve.

1. Cut the **frontal nerve** near the apex of the orbit and reflect it anteriorly.
2. Cut the **levator palpebrae superioris** muscle near the upper eyelid and reflect it posteriorly.
3. Cut the **superior rectus muscle** near the eyeball and reflect it posteriorly.

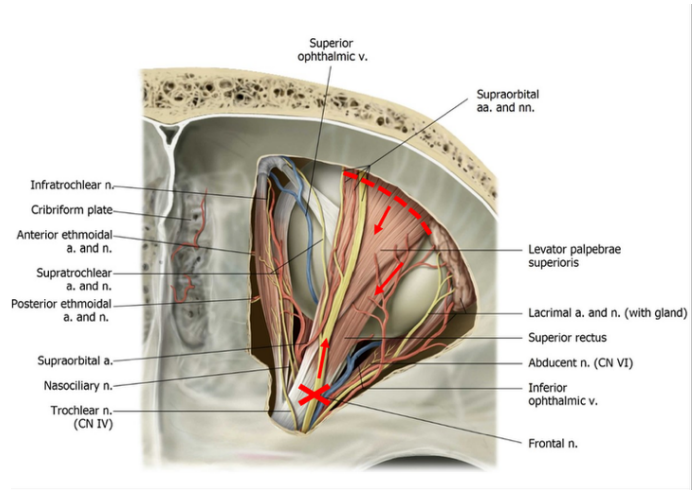

Figure 7.

You may be able to identify the thin, white **superior division of the oculomotor nerve** penetrating the inferior surfaces of the superior rectus and levator palpebrae superioris muscles, after they have been reflected.

Identify the **optic nerve** in the center of the orbit.

IS THE OPTIC NERVE REALLY A NERVE?



In the strictest sense, it is not, since it is an extension of the CNS, and surrounded by all three layers of meninges. In histology you will see how the cell bodies of special sensory neurons within the optic nerves are located in the retinas.

Locate these three structures which cross the superior surface of the optic nerve, and course from lateral to medial in the orbit:

- 1 **Ophthalmic artery:** Tortuous and thin.
- 2 **Superior ophthalmic vein** (large, flat, pale, and collapsed)
- 3 **Nasociliary nerve:** As it reaches the medial wall of the orbit, it gives off the **anterior and posterior ethmoidal nerves**. The nasociliary nerve continues into the medial upper eyelid as the **infratrochlear nerve**.

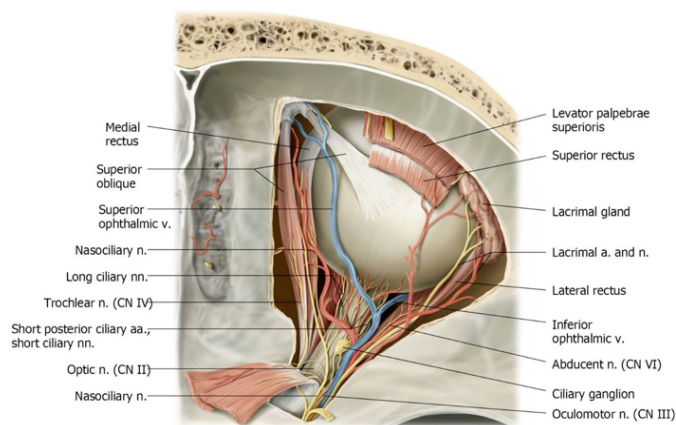

Figure 8.

Clean the **lateral rectus muscle**. Probe the *medial surface of the muscle* and locate the **abducens nerve** entering the muscle. It is white and flat.

Ciliary Nerves, Vessels, and Ganglion

Follow the **optic nerve** forward to the eyeball and see if you can see some delicate **ciliary nerves and vessels** coursing with it into the eyeball. Use the magnifying glass!!

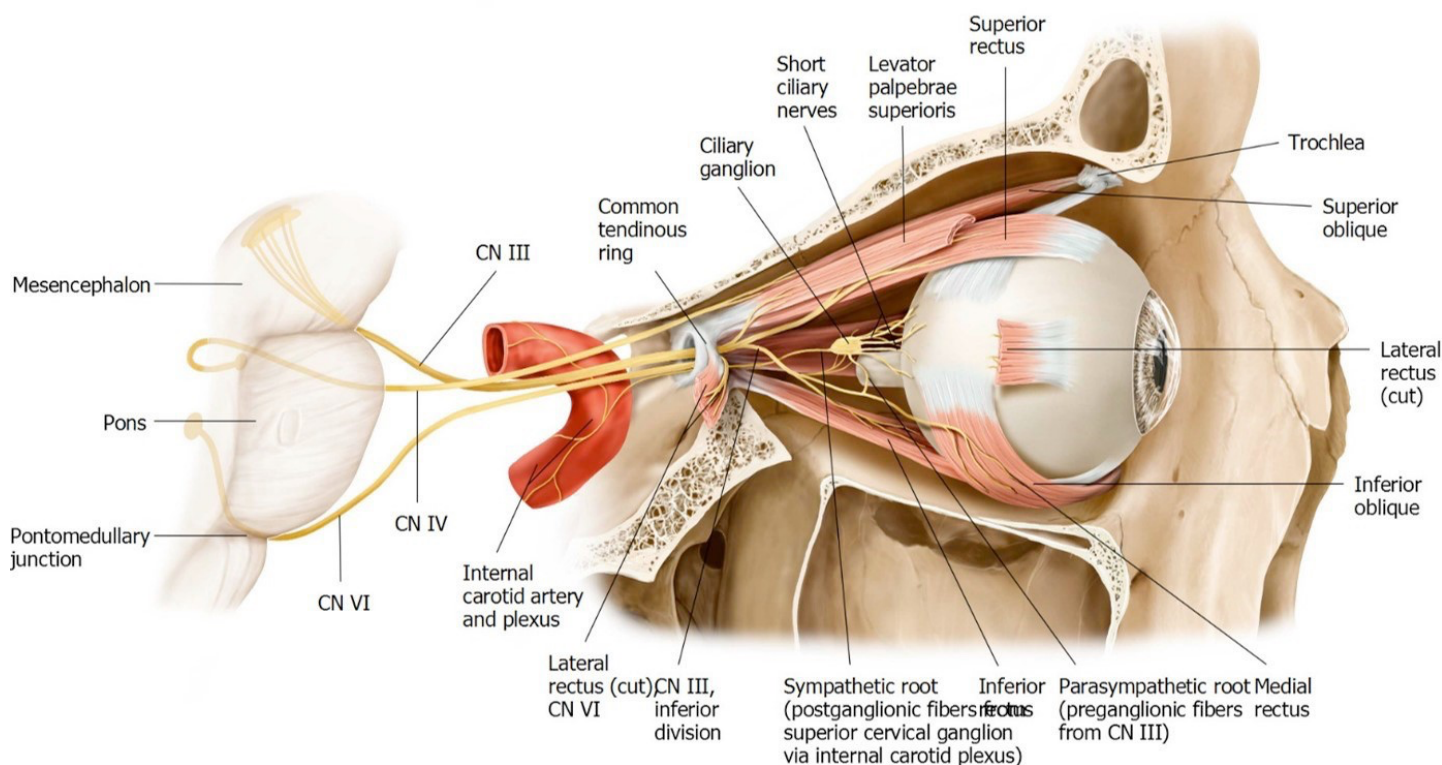

Figure 9.

It is very difficult to locate the **ciliary ganglion** (a parasympathetic ganglion within the orbit) and to distinguish the two ciliary nerves—but you should have a look nonetheless and develop a conceptual understanding of the components within the **long and short ciliary nerves**.

Following is a rundown:

- **Long ciliary nerves** [branches of the **nasociliary nerve (V₁)**] are located on the medial side of the optic nerve. They carry:
 - 1 Post-Ganglionic sympathetic fibers from the superior cervical ganglion to the eyeball (*dilate the pupil*) and
 - 2 Somatic afferent fibers that transmit general sensation from the eyeball (e.g. = *touch and pain from the cornea*).

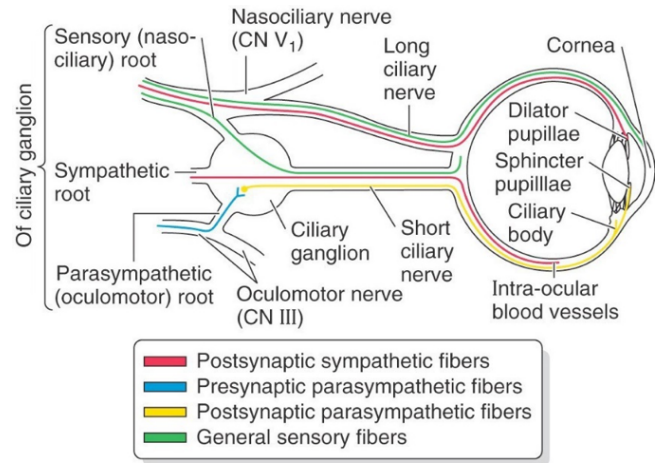

Figure 10. Clinically Oriented Anatomy, 7e, Figure 7.58.

- **Short ciliary nerves** (branches of the **ciliary ganglion**): The ganglion is about the size of a pinhead, just lateral to the optic nerve, between it and the lateral rectus muscle. It is **connected to the inferior division of the oculomotor nerve**. Short ciliary nerves carry:
 - 1 Post-Ganglionic sympathetic fibers to the eyeball (*dilate the pupil*)
 - 2 Post-Ganglionic parasympathetic fibers (cell bodies in the ciliary ganglion) to the eyeball (*constrict the pupil and cause the lens to “round up”*), and
 - 3 Somatic afferent fibers from the eyeball that later join the nasociliary nerve.
- The **ciliary ganglion** is one of the parasympathetic ganglia of the head. It receives preganglionic fibers from the Oculomotor nerve (specifically, the inferior division of CN III).

CHALK TALK



Sketch (with color-coding) and discuss the nerve fiber types in the long and short ciliary nerves. Consult Figure 10.

Ophthalmic Artery

If you have removed the roof of the **optic canal**, lift the optic nerve and identify below it the **ophthalmic artery** branching from the **internal carotid artery**. Trace the **ophthalmic artery** (crossing the optic nerve from lateral to medial) forward; clean and locate as many branches as you can. See Figure 11.



NEWS FLASH!

The optic canal contains two structures: the optic nerve (CN II) and the ophthalmic artery.



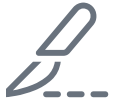

SOME GROUPS: Remove the superior muscles of the orbit.

If your group does not have a good example of the muscles, or if your superior rectus and LPS muscles were damaged in reflection: Consider focusing on the vessels in your orbit.

These select groups can remove the frontal nerve, and then completely remove the posterior stumps of the levator palpebrae superioris and superior rectus.



ALL groups should do their best to find these vessels, even if you don't remove the superior muscles.

The branching pattern of the ophthalmic artery is variable (of course!) but here's a rundown of the branches in order, from proximal to distal (you should be able to identify the branches with *):

- **Central artery of retina**
- ***Lacrimal artery**
- **Posterior ciliary arteries**
- ***Supra-orbital artery**
- **Posterior ethmoidal artery**
- **Anterior ethmoidal artery**
- **Supratrochlear and dorsal nasal arteries**
are the terminal branches

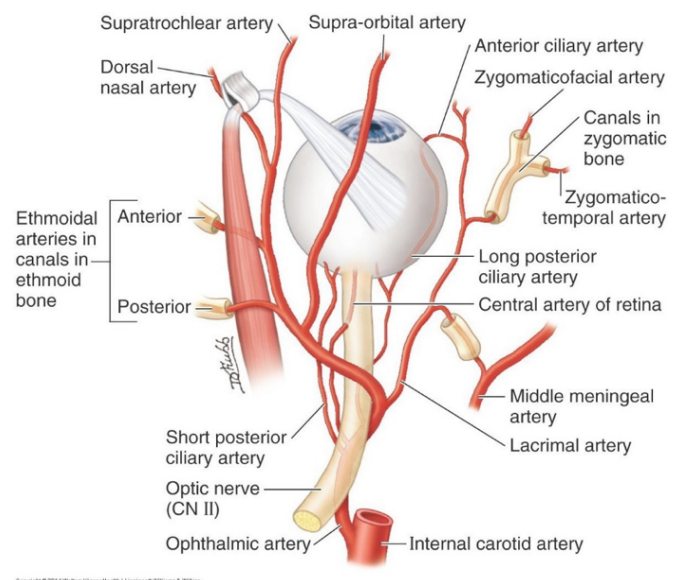

Figure 11.

Superior Ophthalmic Vein

It also crosses from lateral to medial, between the superior rectus muscle and optic nerve. You may not recognize it, as it is usually **pale in color, collapsed, and somewhat tortuous**. See [Figure 8](#).

NOTE



This vessel often perplexes students. Rule out all other structures: nerves are flat and straight; arteries are round and twisty. Once you do this and run out of options: the mystery structure must be the superior ophthalmic vein.

Trace the vein posteriorly and see if you can locate it entering the **cavernous sinus**.

CLINICAL CORRELATION



The superior ophthalmic vein is technically an emissary vein since it connects veins outside the skull (e.g. = on the face and forehead) with a venous sinus inside the skull (the cavernous sinus). The vein is valveless, so infections could pass into the skull from the face or scalp through this route.

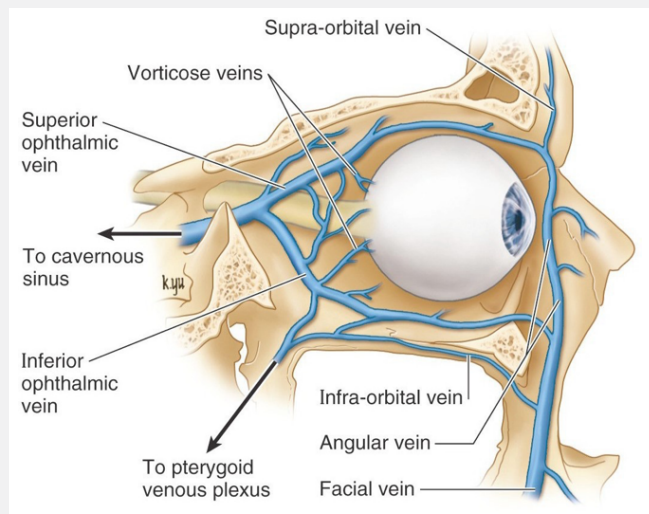

Figure 12.

ANTERIOR APPROACH TO ORBITS

Before dissecting—evert (fold) the donor's upper eyelid away from the eyeball and identify the two parts of the **conjunctiva: bulbar** (on the sclera of the eyeball) **and palpebral** (lining the internal surface of the eyelids).

CLINICAL CORRELATION



The conjunctiva is a clinically important mucous membrane. Infection is called conjunctivitis (“pink eye”).

- The two parts of the conjunctiva meet superiorly and inferiorly deep to the eyelids at the **superior and inferior conjunctival fornices**. Foreign bodies can get into the conjunctival fornices (mud, sand, glass) and contact lenses can get “lost” there too!
- The upper and lower eyelids come together medially near the root of the nose. This “inner corner” is called the **medial angle** or **medial canthus**. Lodged between the eyelids, near the medial canthus, note a reddish mound of tissue = the **lacrimal caruncle**. If you can’t see this on the donor, have a look at your own eyes in the mirror!

QUESTION



The **lacrimal caruncle** contains modified skin and glandular tissue. What is its function? The “Sandman” knows!



Decide if you will remove the eyelids on your side or leave them attached to dissect the layers. Look at the work done by the MS2s on the other side and do the opposite, so you have examples of both!



ONE GROUP: Remove the eyelids on ONE side.

Use scalpel and scissors to remove the upper and lower eyelids. Probe in the upper lateral part of the exposed orbit to find the **lacrimal gland**.

Use the model of the **Lacrimal Apparatus** in lab to study its parts: **lacrimal gland**, **lacrimal ducts**, **lacrimal puncta**, **lacrimal canaliculi**, **lacrimal sac**, and **nasolacrimal duct**.

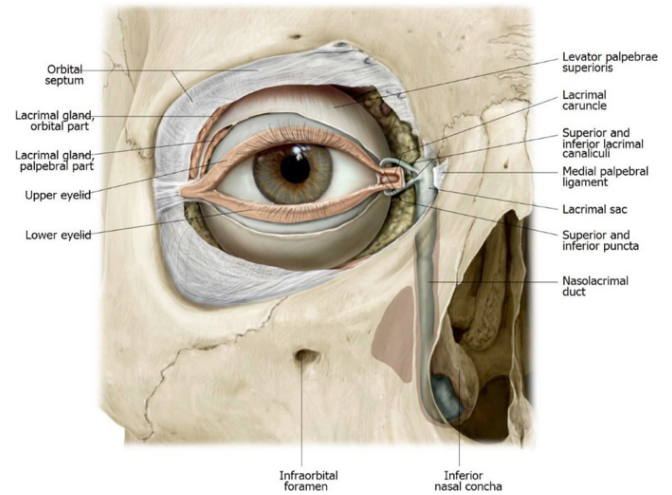

Figure 13.

CHALK TALK



Sketch and discuss the flow of tears from the lacrimal gland, across the eyeball, and into the lacrimal sac. Where does the nasolacrimal duct drain? *Think back to when you studied the respiratory system and see if you can remember the specific area the duct opens into.*



Remove fat and connective tissue from around the eyeball.

- Mobilize the eyeball and identify the attachments of the **rectus muscles** to the eyeball—they attach around the eyeball 90 degrees apart.

This anterior view is best for visualizing the **inferior oblique muscle**. Note its attachment to the floor of the orbit. Lift the eyeball and find the **inferior rectus muscle**. **How is it related to the inferior oblique?** See Figure 14.

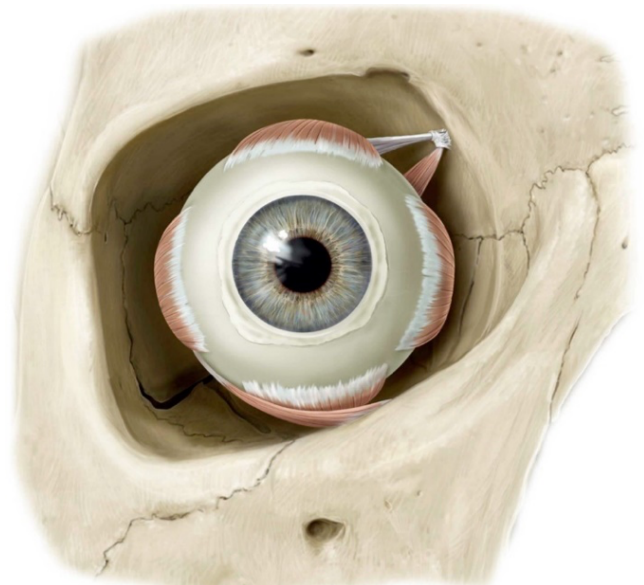

Figure 14.

QUESTION



Can you see the **inferior division of the Oculomotor nerve** passing forward in the floor of the orbit? It innervates the **inferior oblique** and **inferior rectus**, as well as the **medial rectus**.



OTHER GROUP: with the eyelids intact, dissect the upper eyelid.

Carefully remove the skin from the upper eyelid with a SHARP scalpel and forceps. Note how thin the skin is and that the superficial fascia of the eyelid is a shallow layer of connective tissue with no fat (blood can gather here if you get a “black eye”). Observe the **palpebral part of the orbicularis oculi muscle** in the eyelid. It is responsible for closing the eyelid each time we blink. The orbicularis oculi also has a large **orbital part** that encircles the entire orbit. This part is involved in forceful closure of the eyelid.

Tarsal plates are dense connective tissue in which **tarsal glands** are embedded. **Tarsal plates give shape and strength to the eyelids.** The tarsal plate is largest in the upper eyelid. The tendon of the **levator palpebrae superioris muscle inserts into the superior border of the tarsal plate in the upper eyelid.** With scissor or a sharp scalpel, remove the thin palpebral part of the orbicularis oculi to find the superior tarsal plate.

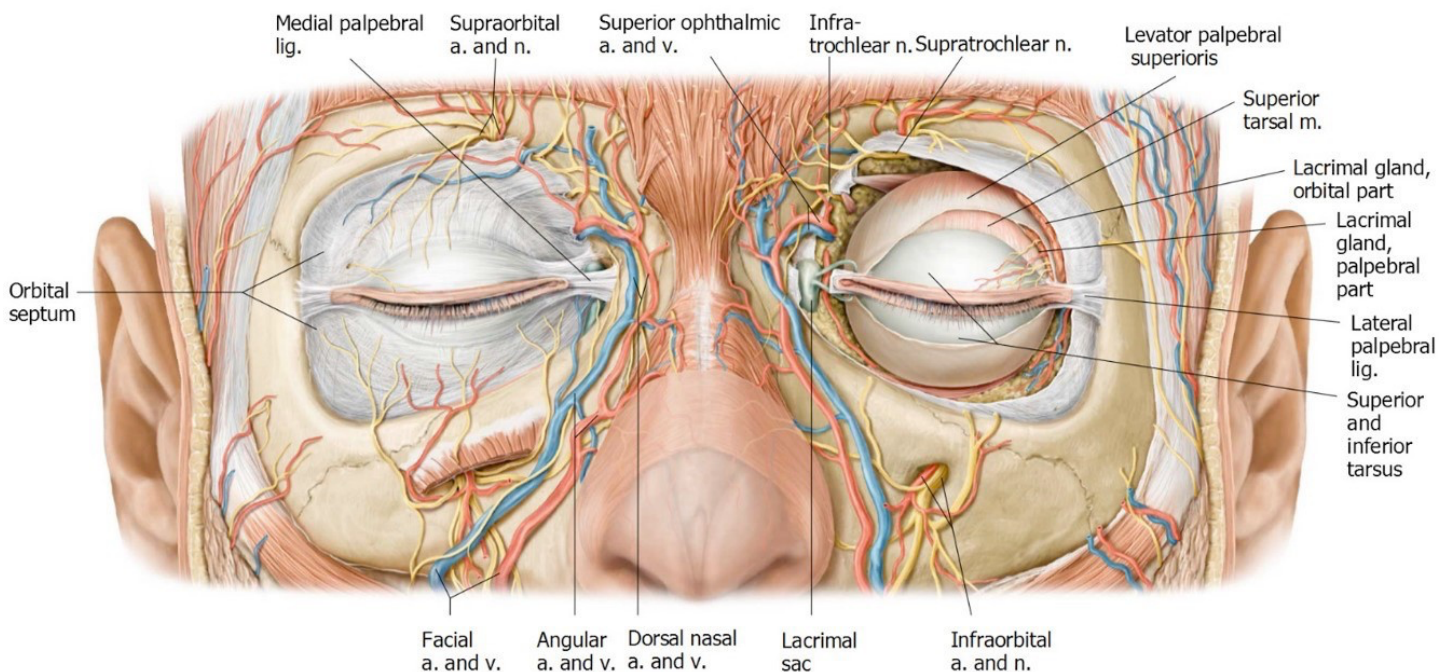

Figure 15.

Tarsal glands are arranged vertically in rows within the tarsal plates. Their ducts open along the margins of the eyelids near the eyelashes. Tarsal glands make an oily substance that

- 1 waterproofs the edges of the eyelids to prevent tears from seeping onto the face, and
- 2 is mixed with tears to prevent their rapid evaporation.

Summary

The layers of the upper eyelid, from superficial to deep:

- 1 Skin and superficial fascia
- 2 Palpebral part of orbicularis oculi
- 3 Tendon of levator palpebrae superioris, and tarsal plate
- 4 Palpebral conjunctiva.

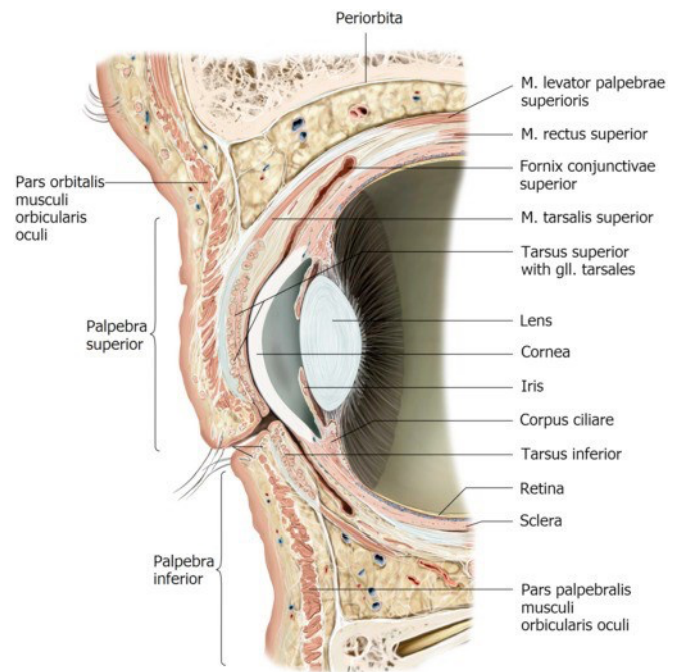

Figure 16. Eyelids and conjunctiva. Figure 20.2 A. Anatomy: An Essential Textbook, 2nd Ed., ©2018 Thieme Medical Publishers, Inc. All Rights Reserved.

THE EAR

In gross anatomy we will focus on the external and middle portions of the ear.

SKULL REVIEW: Grab a skull and locate the following bony parts:

- **Temporal bone: squamous, tympanic and petrous parts**
- **External acoustic meatus**
- **Internal acoustic meatus**
- **Stylomastoid foramen**
- **Mastoid process of temporal bone**
- **Foramen lacerum**
- **Groove for the greater petrosal nerve** (a crack in the bone, extending from the petrous temporal bone to the foramen lacerum)

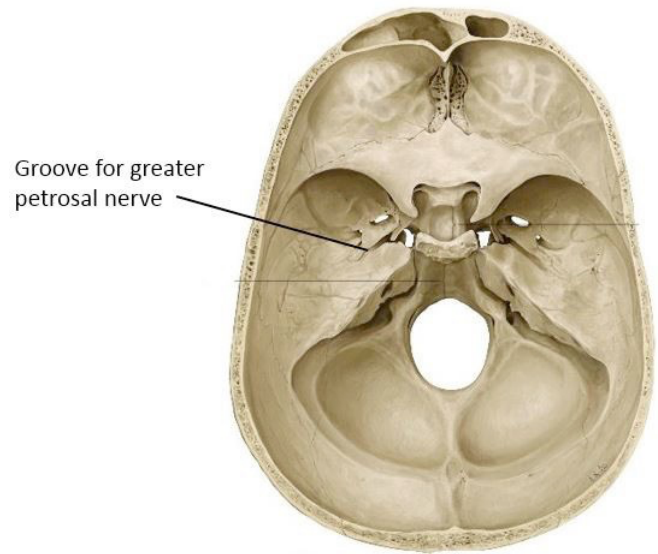

Figure 17.

External Ear

Examine the auricle (aka = pinna) and name its parts.

- **Helix**
- **Antihelix**
- **Scaphoid fossa**
- **Concha**
- **Tragus**
- **Antitragus**
- **Lobule**

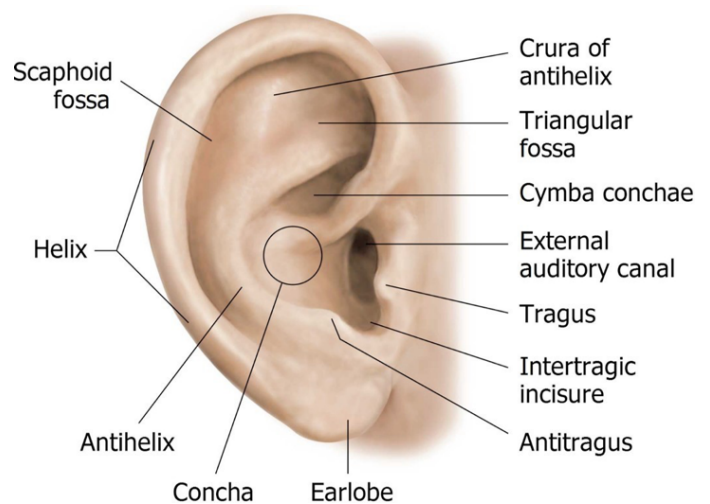

Figure 18.

Middle Ear

Study a Model of the Tympanic Cavity

Review the bony walls of the tympanic cavity (and their relationships to nearby structures) using the “BOX” visual analogy.

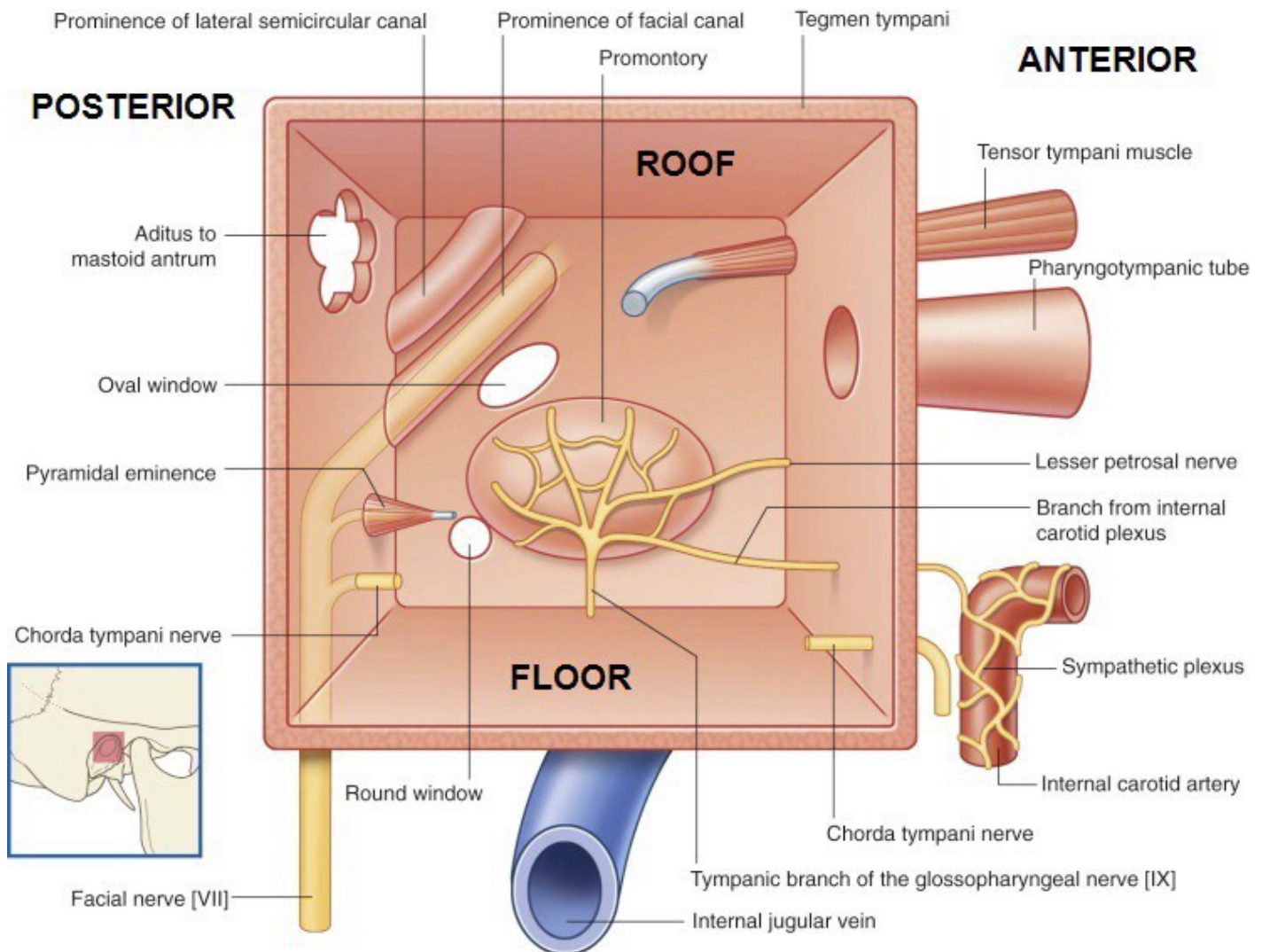

Figure 19.

The walls of the tympanic cavity are made of thin plates of bone.

- **Roof:** The bony roof is called the **Tegmen tympani**—separates the tympanic cavity from the middle cranial fossa above.
- **Floor:** The **internal jugular vein** is below the bony floor.
- **Lateral Wall:** The **tympanic membrane** separates the tympanic cavity from the **external acoustic meatus**.
- **Medial Wall:** Separates the tympanic cavity from the **internal ear**. There are two openings on the medial wall:
 - **Oval window** (closed by the footplate of the stapes)
 - **Round window** (closed by the secondary tympanic membrane)
- **Posterior wall:** The **aditus** is an opening on the posterior wall that leads into the **mastoid antrum**. From the mastoid antrum, many tiny membrane-lined **mastoid air cells** sprout.
- **Anterior wall:** Separates the tympanic cavity from the carotid canal containing the **internal carotid artery**. The **pharyngotympanic (Eustachian) tube** opens on the anterior wall of the tympanic cavity.

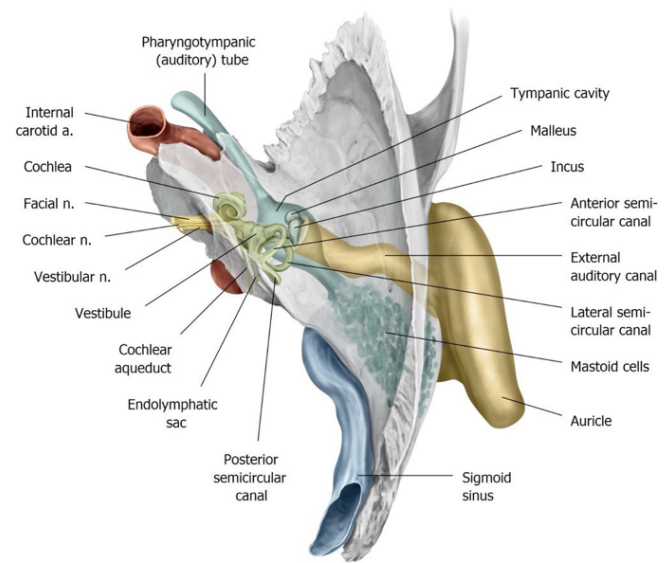

Figure 20.



QUESTION

Where does the other end of the Eustachian tube open?

Study a Model of the Auditory Ossicles

- **Malleus**
 - **Head** (articulates with the body of the incus)
 - **Lateral process**
 - **Handle**
- **Incus**
 - **Body**
 - **Long and short processes**
 - The long process articulates with the stapes
- **Stapes**
 - **Head**
 - **Limbs (crura)**: Connect the head to the footplate
 - **Base** (footplate)

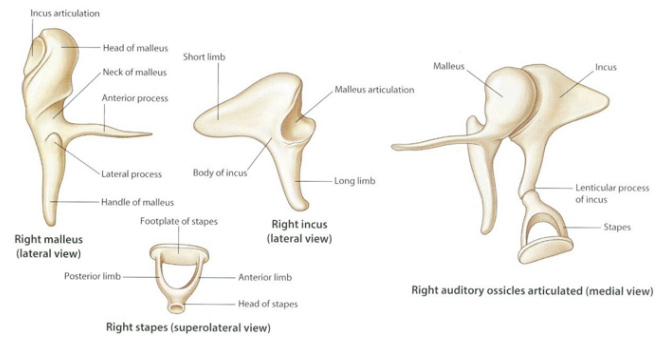

Figure 21.

Note that the ossicles form a chain across the tympanic cavity, from the **tympanic membrane** (lateral) to the **oval window** (medial). The **head of the malleus** and **body of the incus** extend up into the **epitympanic recess** = the part of the tympanic cavity above the tympanic membrane (kind of the like a vaulted ceiling in your Living Room).



Open the roof of the tympanic cavity.



Look at the work done by the MS2s—if you CAN'T see the auditory ossicles, then you can proceed with opening the tympanic cavity on your side.

Strip away the dura from one side of the middle cranial fossa

Locate the **arcuate eminence**—a slight bulge in the floor of the fossa, antero-lateral to the petrous ridge of the temporal bone.

Use a hammer and chisel to fracture the **tegmen tympani** (roof of tympanic cavity) just anterior to the arcuate eminence. Use bone rongeurs or forceps to remove the tegmen tympani piecemeal. This takes skill and a little luck but should allow you to open the roof of the tympanic cavity. Use a magnifying glass to take a peek inside.

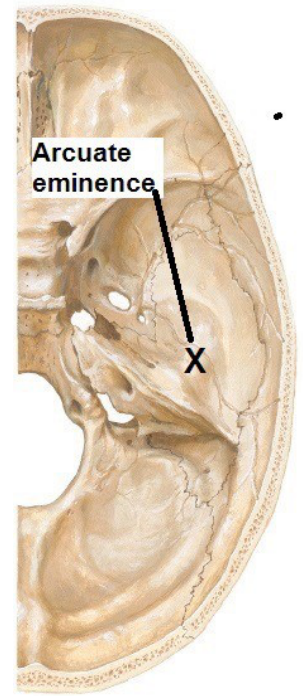

Figure 22.

As you break away the roof of the tympanic cavity, also open up the roof of the **facial canal**. Do this by fracturing the petrous temporal bone above the **internal acoustic meatus**. Pick away bone fragments with rongeurs or forceps.

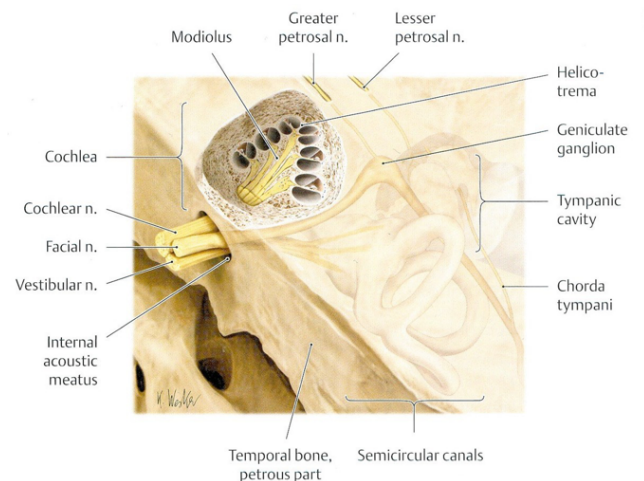

Figure 23.

Now that the tympanic cavity and facial canal are open, identify the following with the help of a magnifying glass and pen light.

- **Head of the malleus:** (Wiggle the malleus and observe the shiny tympanic membrane moving).
- **Body of the incus** articulating with the malleus. Use a penlight as you peer into the tympanic cavity.

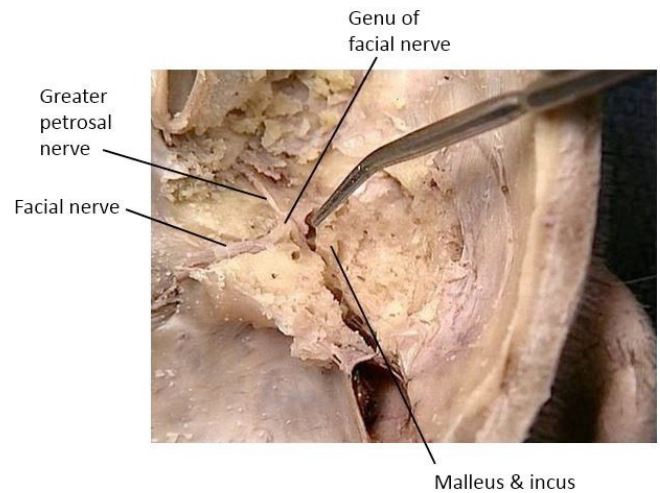

Figure 24.

- **Facial nerve:** After passing through the internal acoustic meatus it enters the facial canal and heads laterally, Before reaching the tympanic cavity it bends sharply posteriorly, making an almost 90 degree turn. This is the **genu of the facial nerve** and is the location of the geniculate ganglion (the sensory ganglion of the facial nerve)
- **Greater petrosal nerve** leaving the facial nerve at the genu. It moves anteriorly to enter the floor of the middle cranial fossa.

What is the function of the greater petrosal nerve (what nerve fiber types does it carry)? Consult the “Conley-gram” drawing of the facial nerve for review.

- You will also see the **vestibulocochlear nerve** entering the internal acoustic meatus.

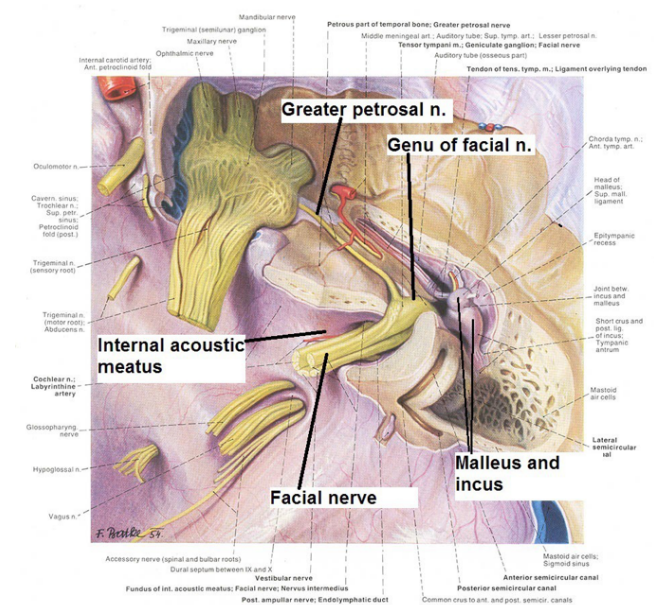

Figure 25.



BE SURE TO TAKE A STROLL AROUND THE LAB TO LOOK AT OTHER TEAMS' WORK.

*Opening the tympanic cavity and facial canal is very difficult,
and it takes a little bit of luck.*

DON'T BE DISCOURAGED!

CHECKLIST, LAB #24

REVIEW AND MAKE SURE YOU HAVE IDENTIFIED EACH OF THE STRUCTURES BELOW.

- Review the bony anatomy of orbit and foramina associated with orbital walls—structures listed earlier.
- Review the bony anatomy associated with the middle ear—structures listed earlier.
- Review your dissection and make sure you have identified each of the structures in the checklists that follow.

MUSCLES

- ☐ Superior, inferior, medial, and lateral rectus muscles
- ☐ Superior and inferior oblique muscles
- ☐ Levator palpebrae superioris muscle
- ☐ Orbicularis oculi muscle—a muscle of facial expression

NERVES

- Optic
- Oculomotor (superior and inferior divisions are wish list items)
- Trochlear
- Abducens
- Branches of the ophthalmic nerve (V1):
 - Lacrimal
 - Frontal
 - Supra-orbital and supratrochlear
 - Nasociliary

VESSELS

- Ophthalmic artery
- Lacrimal artery
- Supra-orbital artery
- Superior ophthalmic vein

OTHER

- Ciliary ganglion (wish list item—you are a superstar if you can locate it)
- Eyelids
- Bulbar and palpebral parts of conjunctiva
- Superior/inferior conjunctival fornices
- Lacrimal gland
- Tarsal plate (upper eyelid)

LACRIMAL APPARATUS: ON THE MODEL

- ☐ Lacrimal gland
- ☐ Lacrimal puncta
- ☐ Lacrimal canaliculi
- ☐ Lacrimal sac
- ☐ Nasolacrimal duct

EXTERNAL EAR

- ☐ Auricle
- ☐ Helix and antihelix
- ☐ Concha
- ☐ Tragus
- ☐ Lobule
- ☐ External acoustic meatus
- ☐ Tympanic membrane

MIDDLE EAR DISSECTION

- ☐ Malleus and incus
- ☐ Facial nerve in facial canal
- ☐ Genu of VII (location of Geniculate ganglion)
- ☐ Greater petrosal nerve (wish list item—get a ★ for the day by finding this gem of a nerve)

ON EAR MODELS

- Tegmen tympani
- Promontory
- Oval window and round window
- Mastoid air cells
- Eustachian (Pharyngotympanic) tube
- Tympanic membrane

AUDITORY OSSICLES

- Malleus: Head and handle
- Incus: Head, short and long processes
- Stapes: Head, crura, and base (footplate)